CD30



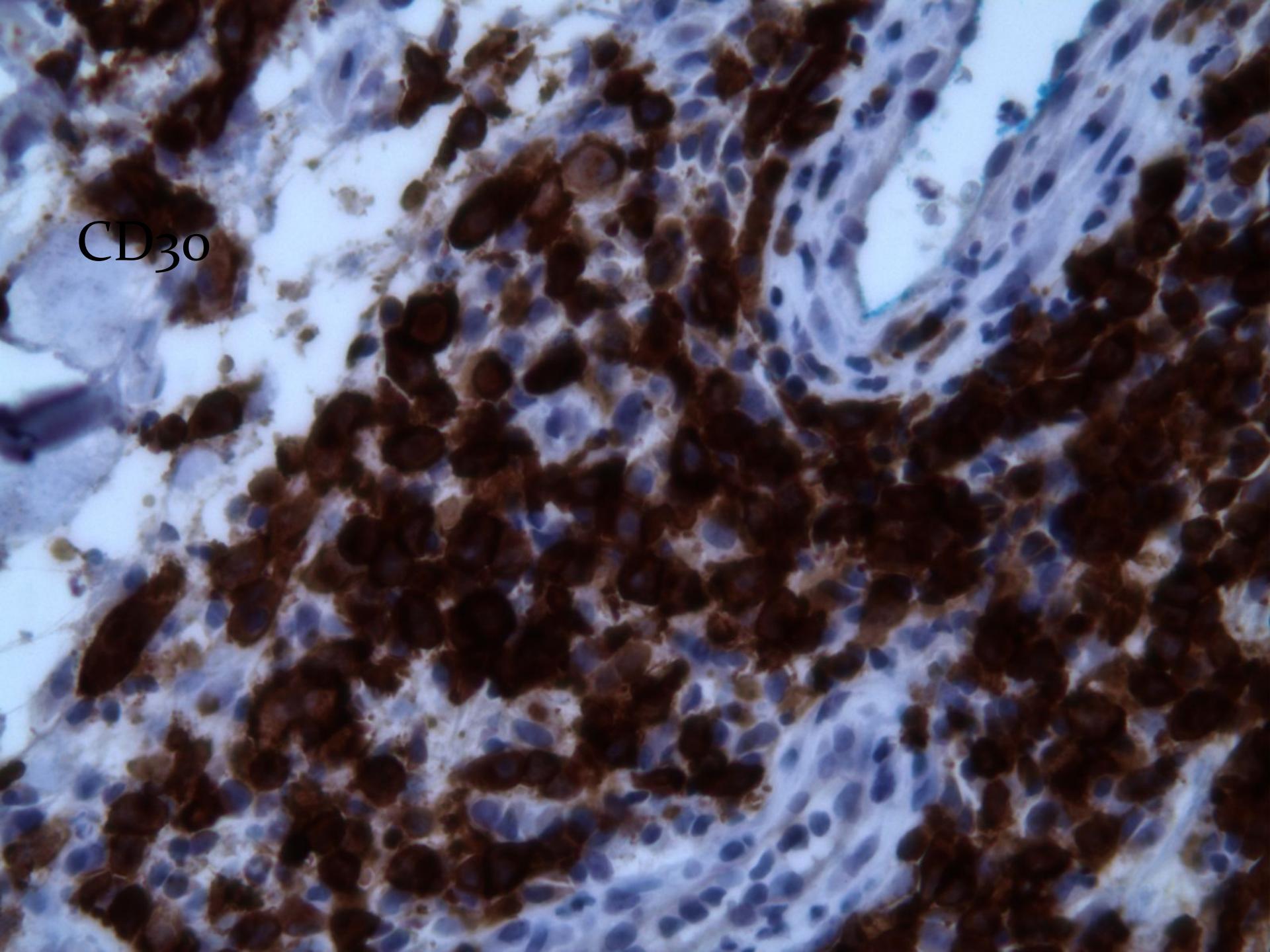

Anaplastic Large Cell Lymphoma
CD30+, Ki-1+

Pearls



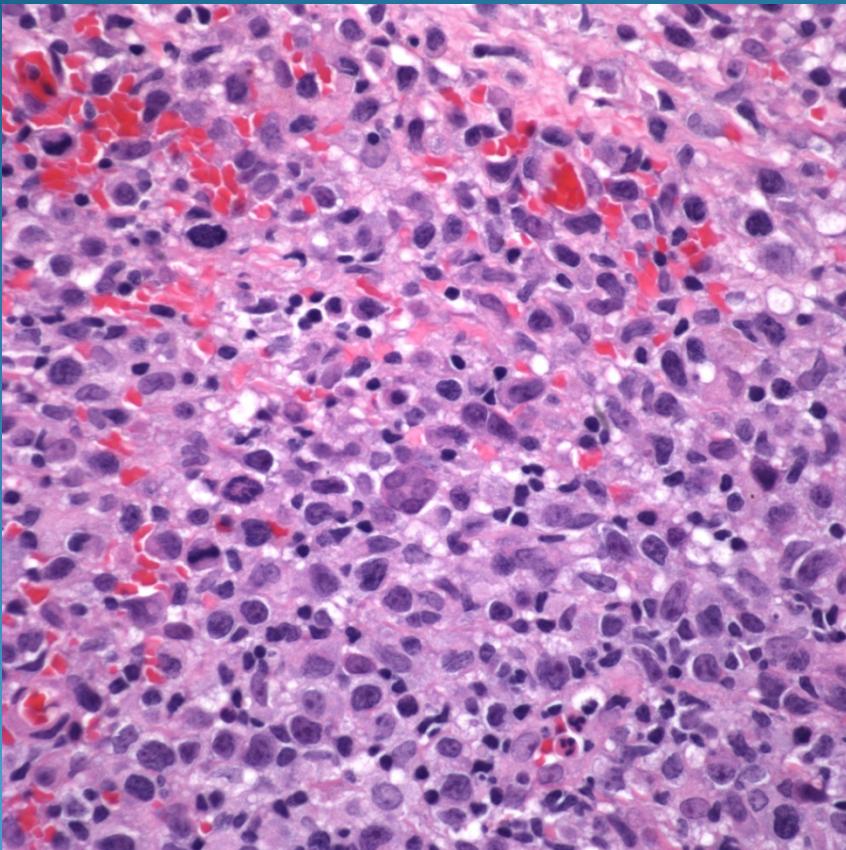

- Diffuse replacement of dermis with cytologically malignant lymphoid cells
- Increased mitotic rate
- Epidermotropism not prominent
- Confirm with CD30
- DDX: Peripheral T-cell lymphoma, metastatic lymphoma, Hodgkins disease, poorly differentiated carcinoma, melanoma